

Off Pump versus On Pump Coronary Revascularization

A Thesis submitted for Partial fulfillment of
MD Degree in Cardiothoracic Surgery

Prepared by

Ahmed Ahmed Fouad Abdelwahab
Assistant Lecturer of Cardiothoracic Surgery
Faculty of Medicine-Ain Shams University

Under the supervision of

Prof. Dr. Mohamed Magdy Moustafa Ali
Prof. of Cardiothoracic Surgery
Faculty of Medicine-Ain Shams University

Prof. Dr. Gamal Samy Syed Mohamed
Prof. of Cardiothoracic Surgery
Faculty of Medicine-Ain Shams University

Prof. Dr. Mohamed Attia Hussein Ahmed
Prof. of Cardiothoracic Surgery
Faculty of Medicine-Ain Shams University

Faculty of Medicine
Ain Shams University
2013

Acknowledgement

I wish to express my thanks to **Prof. Dr. Mohamed Magdy Moustafa Ali** Professor of Cardiothoracic Surgery for his kind supervision and support

I am greatly thankful to **Prof. Dr. Gamal Samy Syed Mohamed** Professor of Cardiothoracic Surgery who learnt me a lot

I am also grateful to **Prof. Dr. Mohamed Atia Husain Ahmed** Professor of Cardiothoracic Surgery for his kindness and help

Ahmed Ahmed Fouad Abdelwahab

Contents

Subjects	Page
Introduction	7
Aim of the Work	10
Review of Literature	12
Patients and Methods	88
Results	91
Discussion	105
Summary	116
Conclusion and Recommendations	120
References	124
Arabic Summary	130

List of Tables

Table Number	Table Name	Page
1	Off-pump coronary artery bypass (OPCAB) Patient selection in early experience	69
2	Patients most likely to benefit from Off-pump coronary artery bypass (OPCAB)	70
3	Essentials of Anesthetic Management in OPCAB	71
4	Grafting Strategy for OPCAB—Easiest to Hardest	81
5	Characteristics of patients in both groups	92
6	Distribution of patients according to anatomical coronary artery disease	94
7	Distribution of patients according to Ejection Fraction (EF)	96
8	Outcome of both groups	97

List of Figures

Figure Number	Figure Name	Page
1	Overview of the coronary arteries in the anterior projection	13
2	Overview of the coronary arteries in the right anterior oblique projection	14
3	Overview of the coronary arteries in the lateral projection	15
4	Left Coronary Artery (LCA)	16
5	Left Coronary Artery Course	17
6	Branches of left main coronary artery	18
7	Relations of left main coronary artery	18
8	Ramus Intermedius branch	19
9	Left anterior descending artery (LAD)	20
10	Diagonal arteries	21
11	Circumflex artery (CX)	22
12	Right coronary artery (RCA)	23
13	Right coronary artery course	24
14	Branches of right coronary artery	24
15	Coronary artery anomalies	27
16	Interarterial left coronary artery	28
17	ALCAPA	29
18	Myocardial bridging	30
19	Coronary artery fistula	31
20	Custom off-pump sternotomy retractor. Note the suture holders and tracts for attachment of stabilizer and suction exposure device	75
21	Extension of the pericardial incision along the right diaphragmatic reflection to create room for the right ventricle during displacement	76
22	Placement of deep pericardial sutures for cardiac displacement during exposure of the posterior circulation	78
23	Attachment of an apical suction device to the epicardial surface to facilitate exposure of the posterior circulation without compression or distortion of the right ventricle	79
24	Suction stabilizer device placed adjacent to the obtuse marginal circumflex branch for local immobilization. Note the Silastic snare around the proximal vessel	80
25	Creation of a motionless, bloodless operative field for a distal anastomosis to the left anterior descending coronary artery by use of a suction exposure device, a proximal Silastic snare, and a misted CO2 blower	82
26	Aortosaphenous vein anastomosis performed in a "clampless" fashion with an anastomotic connector	85
27	Distribution of patients according to sex	93
28	Prevalence of diabetes mellitus in both groups	94
29	Vessel disease in off-pump group	95

30	Vessel disease in on-pump group	95
31	Post operative stroke in both groups	98
32	Post operative renal failure in both groups	99
33	Post operative renal failure in both groups	100
34	Peri-operative myocardial infarction in both groups	101
35	Post operative bleeding in both groups	102
36	Mortality in both groups	104

Introduction

Introduction

Ischemic heart disease is defined as insufficient blood supply to the myocardium due to atherosclerosis in the coronary arteries. Classic symptoms of the disease are angina pectoris and myocardial infarction. **Moller CH et al, 2012.**

Ischemic heart disease can be treated with medical therapy, percutaneous coronary intervention (PCI), or coronary artery bypass grafting (CABG). The choice of intervention depends on the degree of disease and symptoms, as well as patient comorbidity, **Moller CH et al, 2012.**

Coronary artery bypass grafting (CABG) surgery reduces mortality in patients with severe ischemic heart disease, especially those with left main, triple vessel, or single/double vessel disease with stenosis of the proximal left anterior descending (LAD) artery. **André Lamy, 2012.**

Coronary bypass surgery performed without the use of cardiopulmonary bypass (off-pump surgery) has been used sporadically since the beginning of the bypass surgery era in 1967, but the use of this strategy increased substantially during the 1990s. The major reason for the increased use of off-pump surgery was the hope that this strategy would decrease perioperative morbidity and possibly mortality by eliminating cardiopulmonary bypass (on-pump surgery).

The fear concerning off-pump surgery has been that the difficulty of operating with the heart beating would lead to less-complete and less-effective revascularization at the time of surgery and worse long term outcomes. These advantages and disadvantages have been examined in several studies that compared the outcomes of patients undergoing off-pump and on-pump surgery. **Whady Hueb, 2008.**

The absence of guidelines for the use of one or the other technique has allowed individual decision-making according to the experience of the surgeon. The rationality for off-pump surgery is reduced morbidity, and reduced adverse effects attributed to on-pump surgery, including an inflammatory response caused by the circulation of blood through the cardiopulmonary circuit and the formation of microemboli. **Whady Hueb, 2008.**

Cardiopulmonary bypass (CPB) has allowed the establishment of coronary artery bypass graft (CABG) surgery as a safe and effective treatment for patient with ischemic heart disease. However, concern has been raised that CPB may be responsible for CABG-related morbidity, and it has been suggested that CABG surgery itself would be safer without CPB. The development of commercially available cardiac stabilization devices resulted in several large, nonrandomized, retrospective case series demonstrating

that CABG surgery can be performed safely without CPB (off pump) and were suggestive of benefits when compared with conventional CABG. **Wojtek Karolak, 2007.**

Aim of the Work

Aim of the Work

The aim of the study is to compare the short term outcome of off-pump versus on-pump coronary artery revascularization in terms of mortality, and morbidity like stroke, peri-operative myocardial infarction, renal failure, post-operative bleeding, intensive care unit (ICU) stay, hospital stay, and rate of new post-operative atrial fibrillation.

The results of this study will be discussed and compared to similar studies in the literature.

The aim of this study also is to review the recent literature and updates for both the off-pump and on-pump coronary artery revascularization in terms of patient selection, preparation, technique and management.

In this study also we will try to outline the possible recommendations regarding the off-pump and on-pump coronary artery revascularization.

Review of Literature

Review of Literature

Anatomy of Coronary Arteries

Overview of the coronary arteries in different angiographic projections

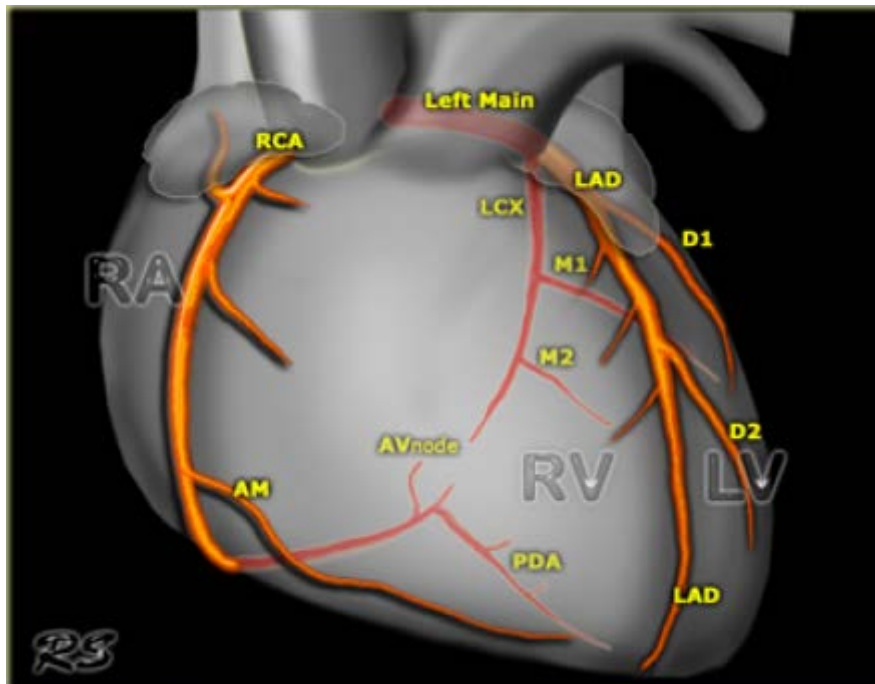

Figure 1: Overview of the coronary arteries in the anterior projection:

- Left Main or left coronary artery (LCA)
 - Left anterior descending (LAD)
 - Diagonal branches (D1, D2)
 - Septal branches
 - Circumflex (Cx)
 - Marginal branches (M1, M2)
- Right coronary artery
 - Acute marginal branch (AM)
 - AV node branch
 - Posterior descending artery (PDA)

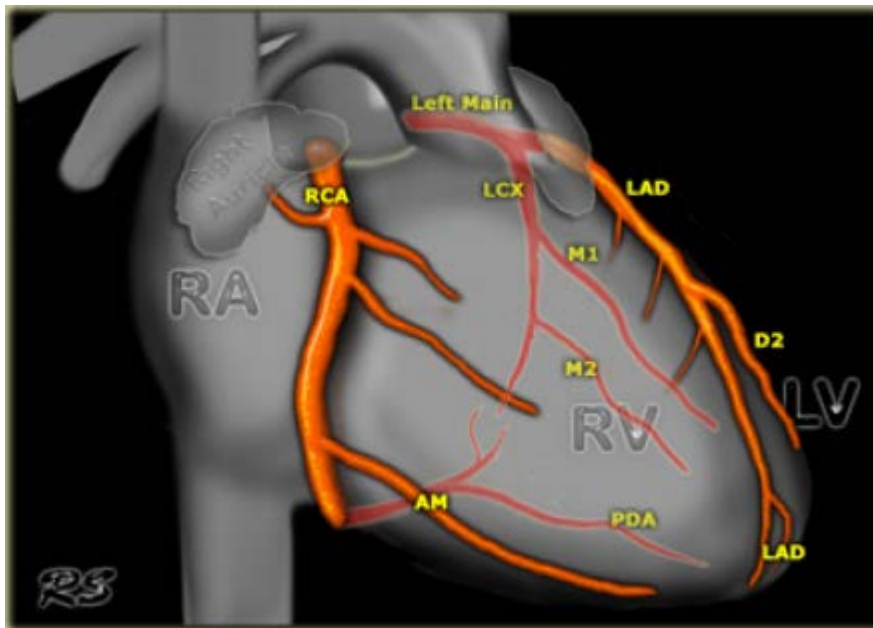

Figure 2: Overview of the coronary arteries in the right anterior oblique projection:

- Left Main or left coronary artery (LCA)
 - Left anterior descending (LAD)
 - Diagonal branches (D1, D2)
 - Septal branches
 - Circumflex (Cx)
 - Marginal branches (M1, M2)
- Right coronary artery
 - Acute marginal branch (AM)
 - AV node branch
 - Posterior descending artery (PDA)

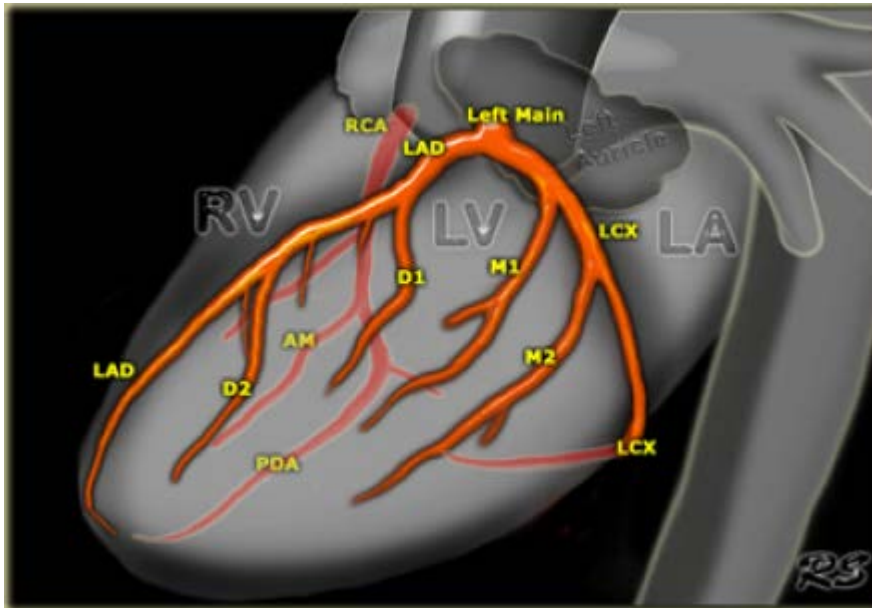

Figure 3: Overview of the coronary arteries in the lateral projection:

- Left Main or left coronary artery (LCA)
 - Left anterior descending (LAD)
 - Diagonal branches (D1, D2)
 - Septal branches
 - Circumflex (Cx)
 - Marginal branches (M1, M2)
- Right coronary artery
 - Acute marginal branch (AM)
 - AV node branch
 - Posterior descending artery (PDA)