

**STUDY OF THE EFFECT OF ALTERATION
OF DIETARY CONSISTENCY ON
MANDIBLE & MASSETER MUSCLE
OF WEANED ALBINO RATS**

Thesis

*Submitted for Partial Fulfillment of the Master
Degree in Anatomy*

Presented by

YASSER METWALLY TAWFICK

M.B., B. CH.

Under Supervision of

Prof. Dr. Kariman El-Gohary

*Professor of Anatomy & Embryology
Department of Anatomy
Ain-Shams University*

Prof. Dr. Mohamed Kamal

*Professor of Anatomy & Embryology
Department of Anatomy
Ain-Shams University*

Prof. Dr. Omar Hussein

*Assistant Professor of Radiodiagnosis
Department of Radiodiagnosis
Ain-Shams University*

**FACULTY OF MEDICINE
AIN-SHAMS UNIVERSITY**

1998



613.93
Y.M.

613.93





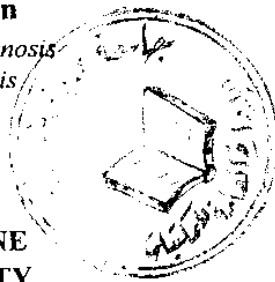

**STUDY OF THE EFFECT OF ALTERATION
OF DIETARY CONSISTENCY ON
MANDIBLE & MASSETER MUSCLE
OF WEANED ALBINO RATS**

Thesis

*Submitted for Partial Fulfillment of the Master
Degree in Anatomy*

Presented by

YASSER METWALLY TAWFICK

M.B., B. CH.

Under Supervision of

Prof. Dr. Kariman El-Gohary

*Professor of Anatomy & Embryology
Department of Anatomy
Ain-Shams University*

Prof. Dr. Mohamed Kamal

*Professor of Anatomy & Embryology
Department of Anatomy
Ain-Shams University*

Prof. Dr. Omar Hussein

*Assistant Professor of Radiodiagnosis
Department of Radiodiagnosis
Ain-Shams University*

**FACULTY OF MEDICINE
AIN-SHAMS UNIVERSITY
1998**

ACKNOWLEDGMENT

*I am very grateful to my supervisors, **Prof. Dr. KARIMAN EL-GOHARY**, Professor of Anatomy and Embryology, Faculty of Medicine, Ain Shams University. I sincerely appreciate her great efforts without which this work could not have been achieved.*

*My deepest thanks to **Prof. Dr. MOHAMED KAMAL TAWFICK**, Professor of Anatomy and Embryology, Faculty of Medicine, Ain Shams University. His great advice and help had been my guide line althrough.*

*I am also grateful to **Prof. Dr. OMAR HUSSEIN OMAR**, Assistant Professor of Radiodiagnosis, Faculty of Medicine, Ain Shams University, who provided me with very up to date radiological techniques, and removed any obstacle in my way.*

*Also, thanks a lot for **Dr. HOWAIDA ABDEL-AZIM ARAFAT**, Lecturer of Histology, Faculty of Medicine Ain Shams University, who had been very beneficial to me by her experience in image analysis technique.*

*Also, thanks very much for all the staff in Medical Research Center, Ain Shams University; **Prof. Dr. ADEL EL-MESSEIRY**, **Dr. AHMED ABDEL-BASET** and **Dr. AWATEF ABDEL-HAMID**, who helped me very much althrough the steps of the experimental work, they provided a warm atmosphere in the sense of team work.*

CONTENTS

	<u>Page</u>
INTRODUCTION	1
REVIEW OF LITERATURE	3
I. Dental Anatomy of the Rat	3
II. Effect of change in Dietary Consistency On :	8
A- Mandible and Teeth	8
B- Masseter Muscle	12
MATERIAL AND METHODS	19
RESULTS	24
I. Weight of Rats	24
II. Mandible	26
III. Masseter Muscle	37
DISCUSSION	51
SUMMARY	59
ABSTRACT	61
REFERENCES	62
ARABIC SUMMARY.	

LIST OF FIGURES

	<u>Page</u>
Figures showing rat's mandible :	
Figs. (1) and (2)	27
Figs. (3) and (4)	30
Figs. (5) and (6)	31
Figs. (7) and (8) [X-ray pictures]	32
Figures showing the rat's masseter muscle :	
• Gross Anatomy :	
Fig. (9)	38
Fig. (10) [Parotid gland and parotid duct]	38
• Microscopic Anatomy :	
- <i>Extrafusal fibers :</i>	
Figs. (11) and (12)	40
Figs. (13) and (14)	41
Figs. (15) and (16)	42
Figs. (19) and (20)	45
Figs. (21) and (22)	46
- <i>Muscle Spindle :</i>	
Figs. (17) and (18)	43
Figs. (23) and (24)	47

LIST OF DIAGRAMS

	<u>Page</u>
Diagram (1) : Showing the diameters of the rat's mandible	22
Diagram (2) : Showing outer surface of the rat's mandible	28
Diagram (3) : Showing inner surface of the rat's mandible	28

