شبكة المعلومات الجامعية





شبكة المعلومات الجامعية

جامعة عين شمس

التوثيق الالكتروني والميكروفيلم

قسم

نقسم بالله العظيم أن المادة التي تم توثيقها وتسجيلها
على هذه الأفلام قد أعدت دون أية تغيرات



يجب أن

تحفظ هذه الأفلام بعيدا عن الغبار

في درجة حرارة من ١٥-٢٥ مئوية ورطوبة نسبية من ٢٠-٤٠%

To be Kept away from Dust in Dry Cool place of
15-25- c and relative humidity 20-40%



شبكة المعلومات الجامعية التوثيق الالكتروني والميكرو فيلم

بعض الوثائق
مطلوبة
Ain Shams University
International Network
جامعة عين شمس

شبكة المعلومات الجامعية
@ ASUNET

بالرسالة صفحات لح



شبكة المعلومات الجامعية
@ ASUNET



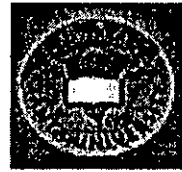

617,98

Submitted for partial fulfillment of the M. Sc. degree in the
General surgery

C. J. Smith



Prof. Dr.

**Professor of cardiothoracic surgery
Faculty of Medicine
Tanta University**

Dr.

Bedir Mostafa Ibrahim™

**Lecturer of Cardio Thoracic Surgery
Faculty of Medicine
Tanta University**

счасть

توقيت الرسالة عليه يوم السبت ١٧/٧/١٤٤٧ هـ
وقيلته يوم السبت (١٧/٧)

بِسْمِ اللَّهِ الرَّحْمَنِ الرَّحِيمِ

﴿أَمَّنْ يُجِيبُ الْمُضْطَرَّ إِذَا دَعَاهُ وَيَكْشِفُ
السُّوءَ وَيَجْعَلُ لَكُمُ خُلَفَاءَ الْأَرْضِ إِلَهُ مَعَ اللَّهِ
قَلِيلًا مَّا تَذَكَّرُونَ﴾

صدق الله العظيم

(سورة النمل: آية ٦٢)

Acknowledgment

First of all and above all, thanks to **ALLAH**, the most merciful, gracious and compassionate.

I wish to convey my sincere appreciations to my *Prof. Dr. Ehab Abd El-Moneim Wahby* Professor of Cardio-Thoracic Surgery, Faculty of Medicine, Tanta University, for his valuable suggestions, advices, generous help and constant support .

I wish to express my sincere thanks and deepest gratitude to my *Prof. Dr. Mohamed Abdelaziz Elmahlawy* , Professor of general and pediatric surgery, Faculty of Medicine, Tanta University, for generous encouragement and support offered to me throughout this work.

I wish to express my thanks to *Dr. Bedir Mostafa Ibrahim*, Lecturer of Cardiothoracic surgery , Faculty of Medicine, Tanta University, for his valuable supervision, continuous help and cooperation.

My thanks are extended to all members of the cardiothoracic surgery Department for their continuous cooperation and assistance during this work.

Great thanks to staffs of pediatric and radiology departments in Tanta faculty of medicine ,for their grateful sharing and supplying this thesis make this work possible.

Last but not least, I would like to express my feelings to all the patients to whom we dedicate all our efforts.

. Contents

	Page
Introduction	1
Review of literature	3
Definition	3
Historical notes	3
Anatomy of the pleural space	4
Pathophysiology	6
Classifications	11
Aetiology	15
Diagnosis of thoracic empyema	17
Management of thoracic empyema	28
Aim of the work	45
Patients and methods	46
Results	57
Discussion	96
Summary and conclusions	108
References	113
Arabic summary	

List of tables

	Page
Table (1): Wheeler classification of parapneumonic effusion.	13
Table (2): Pharmacokinetics of the commonly used fibrinolytics	35
Table (3): the demographic data in each treatment group of our study .	60
Table (4): The presenting symptoms of the patients in our study.	62
Table (5): The pre-admission variables in the treatment groups	64
Table (6): The blood laboratory values in our study .	67
Table (7): Chemical analysis of pleural fluid in our study .	68
Table (8): Culture results of the pleural fluid in each group	70
Table (9): The X-ray finding in each group.	71
Table (10): The results of ultrasound finding revealed in each group .	74
Table (11): the difference in tube drainage between group II and III.	76
Table (12) : Complication noted in the patients had intrapleural fibrinolytic treatment.	78
Table (13) : Treatment outcomes in each group.	82

1
2
3
4
5
6
7
8
9
10
11
12
13
14
15
16
17
18
19
20
21
22
23
24
25
26
27
28
29
30
31
32
33
34
35
36
37
38
39
40
41
42
43
44
45
46
47
48
49
50
51
52
53
54
55
56
57
58
59
60
61
62
63
64
65
66
67
68
69
70
71
72
73
74
75
76
77
78
79
80
81
82
83
84
85
86
87
88
89
90
91
92
93
94
95
96
97
98
99
100