



شبكة المعلومات الجامعية

بسم الله الرحمن الرحيم



شبكة المعلومات الجامعية
@ ASUNET



شبكة المعلومات الجامعية التوثيق الالكتروني والميكروفيلم



شبكة المعلومات الجامعية

جامعة عين شمس

التوثيق الالكتروني والميكروفيلم

قسم

نقسم بالله العظيم أن المادة التي تم توثيقها وتسجيلها
علي هذه الأفلام قد أعدت دون أية تغيرات



يجب أن

تحفظ هذه الأفلام بعيدا عن الغبار

في درجة حرارة من ١٥-٢٥ مئوية ورطوبة نسبية من ٢٠-٤٠%

To be Kept away from Dust in Dry Cool place of
15-25- c and relative humidity 20-40%

بعض الوثائق الأصلية تالفة

بالرسالة صفحات لم ترد بالاصل

THE ROLE OF TRANSRECTAL ULTRASOUND IN THE EVALUATION OF DIFFERENT PROSTATIC LESIONS

616,07575

Thesis

*Submitted in Partial Fulfillment
For the M.Sc. Degree in Radiodiagnosis*

ع. ن. ع. ف

Presented By

USAMA FOUAD AHMED
(M.B.,B.Ch.)

Supervised By

PROF. DR. TAMER AHMED KAMAL

Assistant Professor of Radiodiagnosis
Benha Faculty of Medicine
Zagazig University

DR. AHMED FARID YOUSSEF

Lecturer of Radiodiagnosis
Benha Faculty of Medicine
Zagazig University

DR. MEDHAT MOHAMED REFAAT

Lecturer of Radiodiagnosis
Benha Faculty of Medicine
Zagazig University

DR. KHALED A. ALHAMEED EL-GAMMAL

Lecturer of Urology
Benha Faculty of Medicine
Zagazig University

**RADIODIAGNOSIS DEPARTMENT
BENHA FACULTY OF MEDICINE
ZAGAZIG UNIVERSITY**

1998



بِسْمِ اللَّهِ الرَّحْمَنِ الرَّحِيمِ

﴿قالوا سبحانك لا علم لنا إلا ما
علمتنا إنك أنت العليم الحكيم﴾

صدق الله العظيم

البقرة: آية ٣٢

TO

MY DEAR PARENTS

MY DEAR WIFE

**MY LOVELY KID
AHMED**



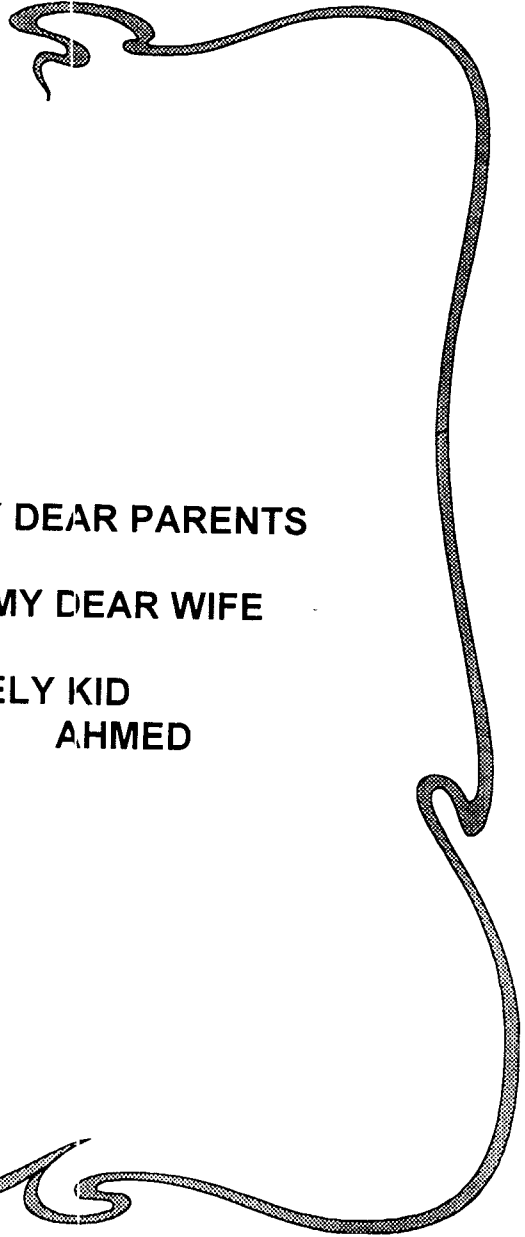

ACKNOWLEDGEMENT

Thanks first and last to **GOD** as we owe him for his great care, support, and guidance in every step in our life.

I would like to express my deepest gratitude and appreciation to **PROF. DR. TAMER AHMED KAMAL**, Assistant Professor of Radiodiagnosis, Benha Faculty of Medicine, for his wise guidance and detailed supervision.

I am deeply thankful to **DR. AHMED FARIED YOUSSEF**, Lecturer of Radiodiagnosis, Benha Faculty of Medicine for his valuable supervision and continuous help.

I would like to thank **DR. MEDHAT MOHAMED REFAAT**, Lecturer of Radiodiagnosis, Benha faculty of Medicine for his help and kind support.

Special acknowledgment is given to **DR. KHALED A. ALHAMEED EL-GAMMAL**, Lecturer of Urology, Benha Faculty of Medicine, for his unfailing advice and generous help.

Finally, I am grateful to all my senior staff- members for their help and cooperation throughout this work.



CONTENTS

	Page
❖ <i>INTRODUCTION</i>	1
❖ <i>REVIEW OF LITERATURE</i>	
- Anatomy of prostate gland	3
- Determination of prostate volume	16
- Pathology of the prostatic lesions	22
- Imaging of the normal prostate	45
- Radiological evaluation of the prostatic lesions.....	71
- Ultrasound guided prostatic biopsy	121
- Transrectal color Doppler U.S.	130
❖ <i>SUBJECTS AND METHODS</i>	131
❖ <i>CASE PRESENTATION</i>	138
❖ <i>DISCUSSION</i>	172
❖ <i>REFERENCES</i>	181
❖ <i>ARABIC SUMMARY</i>	



INTRODUCTION