

شبكة المعلومات الجامعية







شبكة المعلومات الجامعية التوثيق الالكتروني والميكروفيلم



شبكة المعلومات الجامعية

جامعة عين شمس

التوثيق الالكتروني والميكروفيلم

قسم

نقسم بالله العظيم أن المادة التي تم توثيقها وتسجيلها على هذه الأفلام قد أعدت دون أية تغيرات



يجب أن

تحفظ هذه الأفلام بعيدا عن الغبار المنافلام بعيدا عن الغبار المنافلام بعيدا عن الغبار المنافلام من ٢٠-٠٤% مئوية ورطوبة نسبية من ٢٠-٠٤% To be Kept away from Dust in Dry Cool place of 15-25- c and relative humidity 20-40%

يصعب قراءة بعض الوثائق

وثائق لم ترد بلاصل

Let 1 ye



11-11/4/99/4

REAPPRAISAL OF SONOGRAPHIC IDENTIFICATION OF GESTATIONAL AGE IN POSTTERM FETUSES

THESIS

Submitted for Partial Fulfillment of Master Degree in Obstetrics and Gynecology

BY

MOHAMED MAHMOUD FAHMY FATHALLA

(M.B.B.Ch.)

SUPERVISED BY

PROF. DR. SAYED A. ABDULLAH

Professor of Obstetrics and Gynecology, Faculty of Medicine, Assiut University

PROF. DR. MAHER S. MOHAMED

Professor of Obstetrics and Gynecology, Faculty of Medicine, Assiut University

DR. HASSAN SALAH KAMEL

Assistant Professor of Obstetrics and Gynecology,
Faculty of Medicine,
Assiut University

ASSIUT UNIVERSITY 1996







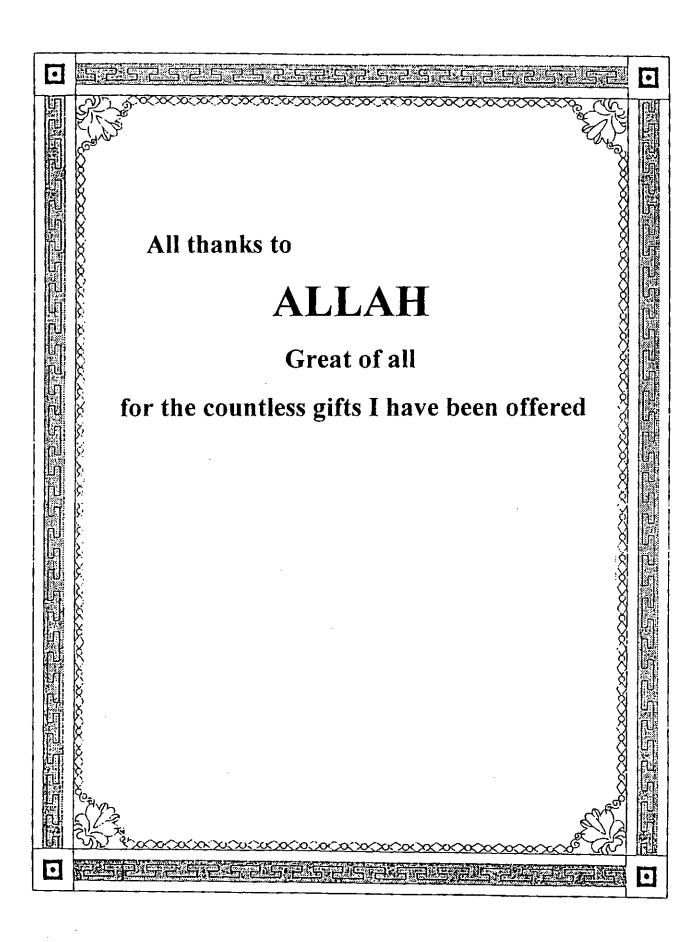

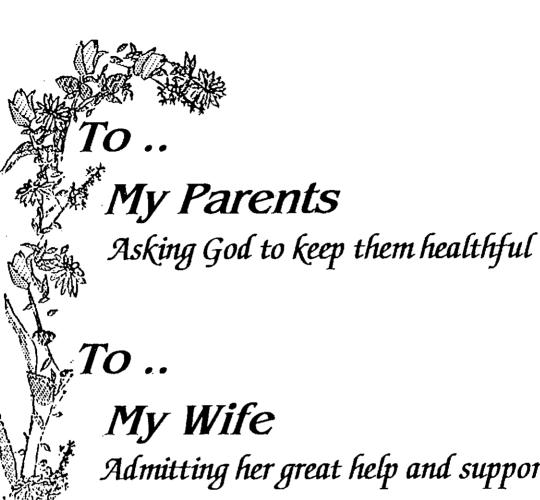

My Wife Admitting her great help and support

M. Fathalla 🗷



ACKNOWLEDGMENT

First, I would like to express my deep gratitude and thanks to *Prof. Dr.*Sayed A. Abdullah, Professor of Obstetrics and Gynaecology, Faculty of Medicine, Assiut University, for his kind help and keen guidance throughout the course of the study. I am so glad to have the opportunity to work under his supervision.

My sincere thanks are also to *Prof. Dr. Maher Salah Mohamed*, Professor of Obstetrics and Gynaecology, Faculty of Medicine, Assiut University, for his cooperation, helpful suggestions and constant encouragement.

To *Dr. Hassan Salah Kamel*, Assistant Professor of Obstetrics and Gynaecology, Faculty of Medicine, Assiut University, a great credit is due. He suggested the subject of the thesis, did with me most of the practical work, revised the thesis and guided me to the recent references. Thanks to his fatherly help and guidence, this work appeared in its current form.

Lastly, my cordial thanks should be offered to all staff members and my colleagues of the Department of Obstetrics and Gynaecology, Faculty of Medicine, Assiut University, for their valuable help and assistance.

Mohamed M.S. Sathalla

ABBREVIATIONS

BPD Biparietal diameter

FML Femur length

HML Humerus length

TBL Tibial length

AC Abdominal circumference

EFW Estimated fetal weight

DFE Distal femoral epiphyseal center

CMG Colonic maturity grade

TCD Transverse cerebellar diameter

FKL Fetal kidney length

FFL Fetal foot length

AFI Amniotic fluid index

Pl. G Placental grade.

Fetal Kidney Length

CONTENTS

]	Page
INTRODUCTION AND AIM OF THE WORK	1
REVIEW OF LITERATURE.	3
• Introduction	3
• Complications of postterm pregnancy	4
• Clinical assessment of gestational age in late third trimester	. 7
Ultrasonography	11
MATERIAL AND METHODS	39
RESULTS	46
DISCUSSION	75
SUMMARY	82
REFERENCES	85
ARABIC SUMMARY	

INTRODUCTION

and

AIM OF

THE WORK

回

CONTROL OF CONTROL O

0