



شبكة المعلومات الجامعية

بسم الله الرحمن الرحيم



شبكة المعلومات الجامعية  
@ ASUNET



# شبكة المعلومات الجامعية التوثيق الالكتروني والميكرو فيلم





شبكة المعلومات الجامعية

# جامعة عين شمس

التوثيق الالكتروني والميكرو فيلم

## قسم

نقسم بالله العظيم أن المادة التي تم توثيقها وتسجيلها  
علي هذه الأفلام قد أعدت دون أية تغيرات



## يجب أن

تحفظ هذه الأفلام بعيدا عن الغبار

في درجة حرارة من ١٥-٢٥ مئوية ورطوبة نسبية من ٢٠-٤٠%

To be Kept away from Dust in Dry Cool place of  
15-25- c and relative humidity 20-40%

# بعض الوثائق الأصلية تالفة

# بالرسالة صفحات لم ترد بالاصل



VVI

# ***Clinicopathological studies on female genital system affection in sheep and goats in Suez Canal area***

**Thesis presented**

**BY**

**Hala Abd El-Moniem Abd El-Hamed Abd El-Moniem  
( B.V.Sc. 1989)**

***Under supervision of***

**Prof. Dr. Osama Aly Mohamed Abdalla**

Prof. of Clinical Pathology and Head of the Department  
Faculty of Veterinary Medicine  
Suez Canal University

*Osama Abdalla*

*Salah EIDin Mesalhy Aly*

*M. Hafez*

**Dr. Salah EIDin Mesalhy Aly**  
Assistant Prof. of pathology  
Faculty of Veterinary Medicine  
Suez Canal University

**Dr. Mohamed Abd El-Moniem Hafez**  
Prof. of Clinical Pathology and Vice-Director  
of Animal Health Research Institute,  
Dokki, Giza

**Thesis submitted**

**To**

**Suez Canal University**  
Faculty of Veterinary Medicine  
Department of clinical pathology

**For**

**The degree of M.V.Sc.  
(Clinical Pathology)**

**(2001)**

Suez canal University  
Faculty of Vet. Medicine  
Department of Clinical Pathology

## Approval Sheet

This is to approve the dissertation presented by **Hala Abd EL-Moniem Abd EL-Hamed** to Suez Canal University entitled (Clinicopathological Studies on Female Genital System Affection in Sheep and goats in Suez Canal Area).

**Prof. Dr.**

**Nariman, M. Mostafa.**

Prof. and Head of  
Clinical Pathology Department  
Faculty of Vet. Med.  
Zagazig University

*Nariman M. M.*

**Prof. Dr.**

**Abd-Alla, A. Mahmoud**

Assist. Prof. of Clinical Pathology  
Faculty of Vet. Med.  
Kafer El-Shekh  
Tanta University

*Abd-Alla A. Mahmoud*

**Prof. Dr.**

**Osama, A. M. Abd-Alla**

Prof. of Clinical Pathology  
And Head Clinical Pathology Dept.  
Faculty of Vet. Med.  
Suez Canal University  
(Supervisor)

*Osama A. Abd-Alla*

**Dr.**

**Salah, E. M. Ali**

Assist. Prof. of Pathology  
Faculty of Vet. Med.  
Suez Canal University  
(Supervisor)

*Salah E. M. Ali*

**Prof. Dr.**

**Mohamed, A. Hafez**

Prof. of Clinical Pathology  
And Vice Director of Animal Health  
Research. Institute, Dokki, Giza.  
(Supervisor)

*M. Hafez*

Approved by Faculty Council in 11 \ 8 \ 2001

## **ACKNOWLEDGMENTS**

First of all, I'm greatly indebted to all of my work and success to our Gracious Allah.

From all my heart, I express my gratitude for the kindness and encouragement of **Prof. Dr. Osama Ali Mohamed Abdalla** Head of Clinical Pathology Department, Faculty Vet. Med., Suez-Canal Univ., for his great help, valuable advice, guidance and supervision.

From all my heart, I am greatly indebted to **Dr. Salah Eldin Mesalhy Aly**, Assistant Prof. of Pathology, Faculty of Vet. Med., Suez Canal Univ. for his great help and performing the histopathological studies, Guidance, valuable and continuous advises and supervision.

I would like to express my deep gratitude to **Prof. Dr. Mohamed Abdel Moniem Hafez**, Prof. of Clinical Pathology and Vice-Director of Animal Health Research Institute, Dokki, Giza for his valuable help during the work.

My deep thanks to **Dr. Magda Sabrey Shabana**, Chief Research of Biochemistry and Director of Ismailia Animal Vet. Lab. for her facilities during this work.

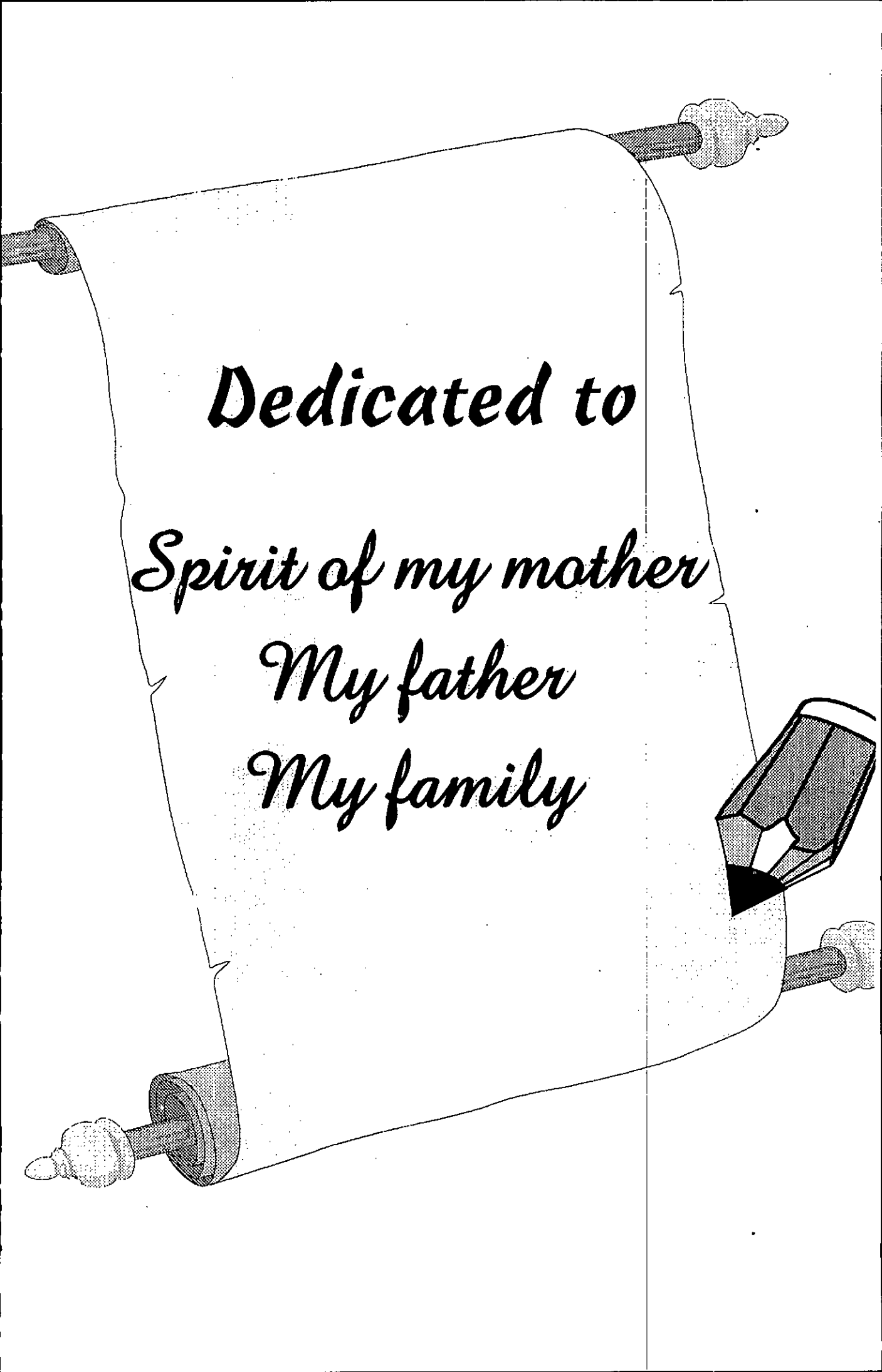
I would like to express my thanks to **Dr. Samy Ismail** Prof. of Microbiology and Head of Brucella Department Animal Health Research Institute, Dokki, Giza for his valuable help during the work.

My deep thanks from my heart to **Dr. Kawather Hussein Ahmed Sabbah** Assistant Researcher in Ismailia Animal Vet. Lab. for her help in this work many thanks to her.

I would like to express my great thanks to all members of Pathology and Clinical Pathology Departments Faculty of Vet. Med., Suez Canal University.

I would like to thank every one helped me to perform this study.



A black and white illustration of a scroll unrolled on a wooden frame. The scroll is held by wooden pegs at the top and bottom. A pencil is shown writing on the right side of the scroll. The text is written in a cursive script.

***Dedicated to***  
*Spirit of my mother*  
*My father*  
*My family*

## ***Contents***

|  |     |
|--|-----|
| Introduction .....                               | 1   |
| Review of literature .....                       | 4   |
| I- Prevalence of female genitalia affections.... | 4   |
| II- Bacteriological examinations.....            | 7   |
| III- Clinical pathology examinations.....        | 13  |
| IV- Patholog of femal genital system.....        | 19  |
| Materials and Methods .....                      | 30  |
| Results .....                                    | 41  |
| Discussion .....                                 | 108 |
| Conclusion .....                                 | 124 |
| English summary .....                            | 126 |
| References .....                                 | 129 |
| Arabic summary                                   |     |

## List of Abbreviation

|        |  |
|--------|--|
| RBCs   | Erythrocytic count in million / $\mu$ l blood  |
| Hb     | Hemoglobin concentration in gm / dl            |
| PCV    | Packed cell volume in %                        |
| WBCs   | Leukocytic count in thousand / $\mu$ l blood   |
| MCV    | Mean corpuscular volume in femtoliter ( fl )   |
| MCH    | Mean corpuscular hemoglobin in picogram ( pg ) |
| MCHC   | Mean corpuscular hemoglobin concentration in % |
| AST    | Aspartate aminotransferase U / L               |
| ALT    | Alanine aminotransferase U / L                 |
| AP     | Alkaline phosphatase U / L                     |
| BUN    | Blood urea nitrogen in mg / dl                 |
| BAPA   | Buffer acidified plate antigen test            |
| RBPT   | Rose Bengal plate test                         |
| TAT    | Tube Agglutination test                        |
| RIV. T | Rivanol test                                   |
| MRT    | Milk ring test                                 |



## List of Tables

|  | Page |
|--|------|
| <b>Table (1):</b> Prevalence of bacterial infection among sheep and goats in the Suez Canal area.....                              | 50   |
| <b>Table (2):</b> Prevalence of bacterial isolates from genitalia of sheep and goats in the Suez Canal area.....                   | 52   |
| <b>Table (3):</b> Pathological effects of the bacterial isolates on the genitalia of examined sheep.                               | 54   |
| <b>Table (4):</b> Pathological effects of the bacterial isolates on the genitalia of examined goats.....                           | 55   |
| <b>Table (5):</b> Serological tests of some examined sheep and goats in the Suez Canal area.....                                   | 56   |
| <b>Table (6):</b> Prevalence of brucellosis among sheep and goats in the Suez Canal area.....                                      | 57   |
| <b>Table (7):</b> Erythrocytic parameters of sheep with infected genitalia in relation to the control (Mean $\pm$ SE).....         | 59   |
| <b>Table (8):</b> Erythrocytic parameters of goats with infected genitalia in relation to the control (Mean $\pm$ SE).....         | 63   |
| <b>Table (9):</b> Leukocytic parameters of sheep with infected genitalia in relation to the control (Mean $\pm$ SE).....           | 67   |
| <b>Table (10):</b> Leukocytic parameters of goats with infected genitalia in relation to the control (Mean $\pm$ SE).....          | 72   |
| <b>Table (11):</b> Liver function tests in sheep with genitalia infected by bacteria in relation to the control (Mean $\pm$ SE).   | 77   |
| <b>Table (12):</b> Liver function tests in goats with genitalia infected by bacteria in relation to the control (Mean $\pm$ SE)... | 82   |
| <b>Table (13):</b> Renal function tests in sheep with genitalia infected by bacteria in relation to the control (Mean $\pm$ SE)... | 87   |
| <b>Table (14):</b> Renal function tests in goats with genitalia infected by bacteria in relation to the control (Mean $\pm$ SE)... | 93   |

## List of figures

- Fig (1): Lymph node, of ewes infected by *Brucella melitensis* showing marked lymphoid depletion. H & E stain, x 250. 99
- Fig (2): Lymph node, of ewes infected by *Brucella melitensis* showing thickening capsule, edema, necrosis of lymphocytes and cellular infiltration in the trabeculae. H & E stain, x 250. 99
- Fig (3): Liver, of ewes infected by *Brucella melitensis*, showing congestion, degenerated and necrotic hepatocytes with mononuclear cells infiltration especially in the portal area. H & E stain, x 250. 100
- Fig (4): Kidney, of ewes infected by *Brucella melitensis*, showing marked tubular nephrosis with atrophid or necrotic glomeruli. H & E stain, x 250. 100
- Fig (5): uterus of ewes infected by *Brucella melitensis* showing atrophy and necrosis of most endometrial glands with leukocytic infiltration and fibrous tissue proliferation. H & E stain, x 250. 101
- Fig (6): Uterus, of ewes infected by *Brucella melitensis*, showing necrotic epithelium and granuloma formation in the endometrium. H & E stain, x 250. 101
- Fig (7): Uterus, of ewes infected by *Brucella melitensis*, showing edema, congestion, leukocytic infiltration and perivascular fibrosis in the myometrium. H & E stain, x 250. 102
- Fig (8): Udder, of ewes infected by *Brucella melitensis*, showing marked necrosis in the acini, numerous mononuclear leukocytic infiltration with edema and thickening of interlobular septa. H & E stain, x 250. 102
- Fig (9): Ovary, of ewes infected by *Enterobacter aerogenes*, showing corpus luteum and degeneration of ovarian follicles. H & E stain, x 250. 103

- Fig (10): Uterus, of ewes infected by *Enterobacter aerogenes*, showing necrosis in the epithelial lining and most endometrial glands with numerous mononuclear leukocytic infiltration. H & E stain, x 250. 103
- Fig (11): Fallopian tube, of ewes infected by *Escherichia coli*, showing edema and mononuclear leukocytic infiltration in the lamina propria. H & E stain, x 250. 104
- Fig (12): Uterus, of ewes infected by *Escherichia coli*, showing extensive necrosis to the endometrial glands with perivascular and periglandular fibrosis. H & E stain, x 250 104
- Fig (13): Ovary, of ewes infected by *Shigella species*, showing degenerated oocytes and mononuclear leukocytic infiltration in the ovarian stroma. H & E stain, x 250. 105
- Fig (14): Uterus of ewes infected by *Shigella species*, showing edema, congestion and cellular infiltration in the myometrium. H & E stain, x 250. 105
- Fig (15): Uterus, of ewes infected by *Staphylococcus aureus*, showing epithelial desquamation, necrotic endometrial glands and edema as well as congestion in the endometrium. H & E stain, x 250. 106
- Fig (16): Cervix, of ewes infected by *Staphylococcus aureus*, showing necrotic epithelium with edema and numerous leukocytes especially neutrophils in the lamina propria. H & E stain, x 250. 106
- Fig (17): Uterus, of ewes infected by *Yersinia enterocolitica*, showing epithelial necrosis, sloughing, glandular necrosis and cystic dilatation . H & E stain, x 250. 107
- Fig (18): Uterus, of ewes infected by *Yersinia enterocolitica*, showing myometrial edema and adenomyosis . H & E stain, x 250. 107



## List of Graphs

|   | Page |
|---|------|
| Graph (1): Prevalence of bacterial infection among sheep and goats in the Suez Canal area.            | 51   |
| Graph (2): Prevalence of bacterial isolates from genitalia of sheep and goats in the Suez Canal area. | 53   |
| Graph (3): Prevalence of brucellosis among sheep and goats in the Suez Canal area.                    | 58   |
| Graph (4): RBCs count ( $10^6/\mu\text{l}$ ) in control and infected genitalia of Sheep.              | 60   |
| Graph (5): Hb concentration (g/dl) in control and infected genitalia of sheep                         | 61   |
| Graph (6): PCV(%) in control and infected genitalia of sheep  | 62   |
| Graph (7): RBCs count ( $10^6/\mu\text{l}$ ) in control and infected genitalia of goats               | 64   |
| Graph (8): Hb concentration (g/dl) in control and infected genitalia of goats                         | 65   |
| Graph (9): PCV(%) in control and infected genitalia of goats  | 66   |
| Graph (10): WBCs count ( $10^3/\mu\text{l}$ ) in control and infected genitalia of sheep              | 68   |
| Graph (11): Neutrophils (%) in control and infected genitalia of sheep                                | 69   |
| Graph (12): Lymphocytes (%) in control and infected genitalia of sheep                                | 70   |
| Graph (13): Monocytes (%) in control and infected genitalia of sheep                                  | 71   |
| Graph (14): WBCs count ( $10^3/\mu\text{l}$ ) in control and infected genitalia of goats              | 73   |
| Graph (15): Neutrophils (%) in control and infected genitalia of goats                                | 74   |
| Graph (16): Lymphocytes (%) in control and infected genitalia of goats                                | 75   |
| Graph (17): Monocytes (%) in control and infected genitalia of goats                                  | 76   |
| Graph (18): ALT (unit/L) in control and infected genitalia of sheep                                   | 78   |
| Graph (19): AST (unit/L) in control and infected genitalia of sheep                                   | 79   |
| Graph (20): AP (unit/L) in control and infected genitalia of sheep                                    | 80   |