

بِسْمِ اللّٰهِ الرَّحْمٰنِ الرَّحِیْمِ





شبكة المعلومات الجامعية التوثيق الالكتروني والميكروفيلم



جامعة عين شمس

التوثيق الإلكتروني والميكروفيلم

قسم

نقسم بالله العظيم أن المادة التي تم توثيقها وتسجيلها
علي هذه الأقراص المدمجة قد أعدت دون أية تغييرات



يجب أن

تحفظ هذه الأقراص المدمجة بعيدا عن الغبار





بالرسالة صفحات لم ترد بالأصل





بعض الوثائق الأصلية تالفة



Medical, Surgical and Interventional Treatment of Cerebral Ischaemia

Essay

*Submitted for Partial Fulfillment of
Master Degree in General Surgery*

Presented by

Hazem Antar Mashaly
M.B., B.Ch. (Ain Shams University)



68875

Supervisors

Prof. Dr. Alaa El-Din Abd El-Hay

Professor and Chairman of Neurosurgery Department
Faculty of Medicine
Ain Shams University



Prof. Dr. Housein Abd El-Alim Boshnak

Professor of General Surgery
Faculty of Medicine
Ain Shams University

617.481

H. A

Dr. Housein Moharram

Assistant professor of Neurosurgery
Faculty of Medicine
Ain Shams University

**Faculty of Medicine
Ain Shams University**

2002



بِسْمِ اللَّهِ الرَّحْمَنِ الرَّحِيمِ

قَالُوا سُبْحَانَكَ لَا عِلْمَ لَنَا إِلَّا مَا عَلَّمْتَنَا
إِنَّكَ أَنْتَ الْعَلِيمُ الْحَكِيمُ

صدق الله العظيم

البقرة الآية ٣٢





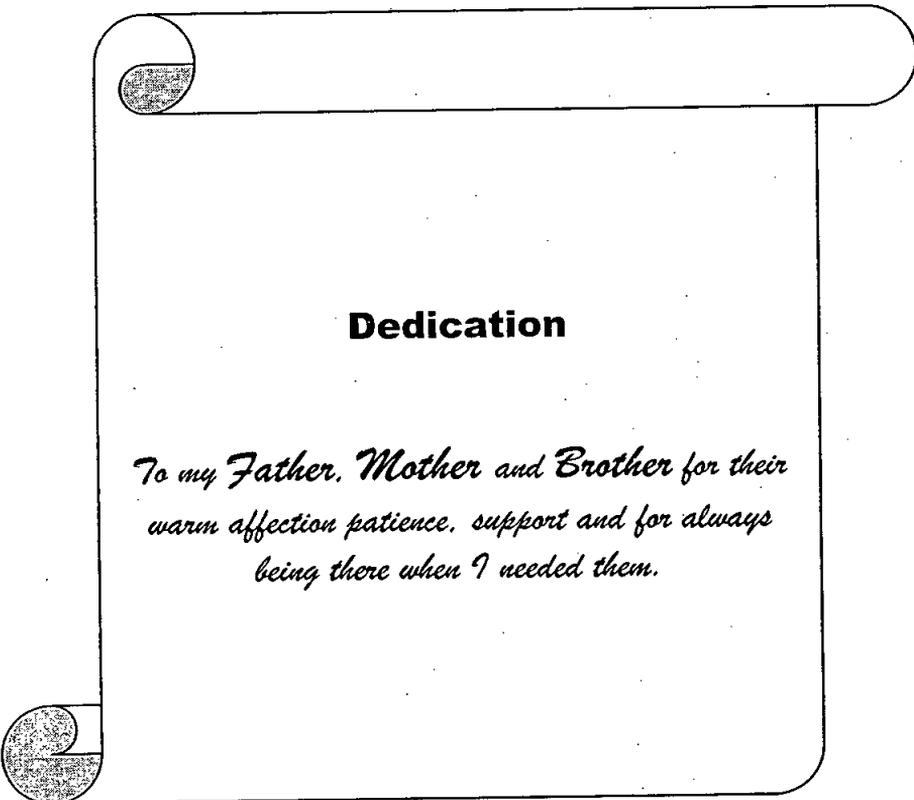

Dedication

*To my Father, Mother and Brother for their
warm affection, patience, support and for always
being there when I needed them.*

Acknowledgement

First and for most, thanks to Allah "The Most Merciful".

I would like to express my deeply felt gratitude to Prof. Dr. Alaa El Din Abd El Hay, Professor and Chairman of Neurosurgery department, Faculty of medicine, Ain Shams University for his continuous guidance, corrections, explanations and support. I wish to be able one day to return to him a part of what he had offered to me.

Thanks for Prof. Dr. Houssein Bashnak, Professor of General Surgery, Faculty of Medicine, Ain Shams University for his continuous help, care and advises.

Special and Great Thanks for Prof. Dr. Houssein Moharam, Assist. Professor of Neurosurgery, Faculty of Medicine, Ain Shams University for his constant encouragement, directions, guidance and support. I will never be able to express my feeling towards him by simple words.

Great appreciation and Gratitude to all my Professors and Colleagues in the Neurosurgical Department in Ain Shams University.

List of Figures

Figure No....		Page
1	Arteries to brain and meninges	7
2	Arteries of brain inferior view	18
3	Arteries of brain medial view	20
4	Arteries of brain inferior view	25
5	The dura mater and venous sinuses	34
6	Schema of the venous sinuses of the dura mater	36
7	The cavernous sinuses	38
8	The sinus at the base of the skull	39
9	Early CT findings of cerebral infarction.	64
10	HMCAS in CT brain	65
11	Left MCA territorial infarction in CT brain	65
12	CT patterns of hemispheric infarction	67
13	CT brain showing brain stem infarction	68
14	CT brain showing hemorrhagic transformation of cerebellar infarction with obstructive hydrocephalus	69
15	CT brain showing hemorrhagic infarction	71

16	Diffusion weighted MRI T2 and DW-MRI	74
17	MRI showing supacute cerebral ischaemia	77
18	MIR showing cerebral venous thrombosis	78
19	DSA showing large ulceration of a plaque in the carotid bulb, and pseudoaneurysm.	81
20	DSA showing high grade circular stenosis in the ICA with small floating thrombus	82
21	Schemma demonstrating pathway of fibrinolysis	98
22	Vascular shunt used in carotid endarterectomy	114
23	Hemashield patch graft used for carotid repair	116
24	Technique of taking suture in patch angioplasty	125
25	Drawing illustrating the mechanism of PTA	145
26	DSA showing excellent immediate results of PTA in a patient with severe ulcerated ICA at the bifurcation	147
27	DSA illustrating the percutaneous transluminal insertion of a stent	