

سامية محمد مصطفى



شبكة المعلومات الجامعية

بسم الله الرحمن الرحيم



سامية محمد مصطفى



شبكة المعلومات الجامعية



شبكة المعلومات الجامعية التوثيق الالكتروني والميكروفيلم



سامية محمد مصطفى



شبكة المعلومات الجامعية

جامعة عين شمس

التوثيق الإلكتروني والميكروفيلم

قسم

نقسم بالله العظيم أن المادة التي تم توثيقها وتسجيلها
علي هذه الأقراص المدمجة قد أعدت دون أية تغيرات



يجب أن

تحفظ هذه الأقراص المدمجة بعيدا عن الغبار



سامية محمد مصطفى



شبكة المعلومات الجامعية



بعض الوثائق الأصلية تالفة



سامية محمد مصطفى



شبكة المعلومات الجامعية



بالرسالة صفحات لم ترد بالأصل



Histological and histochemical study of adult albino rats' ovary in different thyroid states

Thesis

**Submitted for Partial Fulfillment of Master Degree in
Basic Medical Science (Histology)**

By

**Nadia Said Badawy Khair
(MB;BCh.)**

Demonstrator of Histology

Approved by

Prof Dr. Bothina Labib Mahmoud
Professor and head of histology department
Menoufiya University

Prof. Dr. Nadia Fouad HASSAN
Professor and head of histology department
faculty of medicine-Tanta University

Prof. Dr. Samy El-Hussieny Atteya
Professor of histology, Faculty of medicine,
Menoufiya University

2002

B
12/05

Nadia Fouad
Hassan

Dr
Samy Atteya



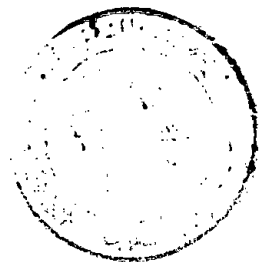

1000 2000
2000 4000

HISTOLOGICAL AND HISTOCHEMICAL STUDY OF ADULT ALBINO RATS' OVARY IN DIFFERENT THYROID STATES

THESIS

**Submitted for partial fulfillment of Master Degree in
Basic Medical science (Histology)**

By

Nadia Said Badawy Khair

(MB; BCH.)

Demonstrator of Histology

Supervisors

Prof. Dr. Samy EL-Hussieny Atteya

Professor of histology
Faculty of Medicine
Menoufiya University



Dr. Maisa Attia Kifafy

Lecturer of histology
Faculty of Medicine
Menoufiya University



**Faculty of Medicine
Menoufiya University**

2002

بسم الله الرحمن الرحيم

”قالوا سبحانك لا علم لنا إلا ما علمتنا إنك

أنت العليم الحكيم“

صدق الله العظيم

سورة البقرة آية (٣٢)

To my small family

ACKNOWLEDGEMENT

First and foremost, thanks are due to ALLAH.

It is a great honor for me to express my deepest gratitude and sincere appreciation to *Prof. Dr. Bothina L. Mahmoud*, Professor and Head of Histology Department, Faculty of Medicine, Menofiya University, for expert guidance, continuous supervision, valuable advice and generous encouragement and support offered to me throughout this work. Without her great effort, time given and scientific experience, this work wouldn't come out.

I would like to express my greatest appreciation and thanks to *Prof. Dr. Samy H. Atteya*, Professor of Histology, Faculty of Medicine, Menofiya University, for valuable support throughout this work.

I wish to express my deepest thanks to *Dr. Dr. Maisa A. Kifafy*, Lecturer of Histology, Faculty of Medicine, Menofiya University, for kind supervision, sincere guidance and cooperation throughout this work.

I would like to express my special sincere thanks and deep gratitude to *Dr. Magda A. Mansour*, Lecturer of Histology, Faculty of Medicine, Menofiya University, for great help and cooperation.

I am deeply grateful to my colleagues in the Histology department, Faculty of Medicine, Menofiya University, for their cooperation and encouragement.

Thanks are extended to every one helped me in this work.

