بسم الله الرحمن الرحيم





شبكة المعلومات الجامعية التوثيق الالكتروني والميكرو فيلم



جامعة عين شمس

التوثيق الإلكتروني والميكروفيلم

قسم

نقسم بالله العظيم أن المادة التي تم توثيقها وتسجيلها
علي هذه الأقراص المدمجة قد أعدت دون أية تغيرات



يجب أن

تحفظ هذه الأقراص المدمجة بعيدا عن الغبار



بعض الوثائق الأصلية تالفة





بالرسالة صفحات
لم ترد بالأصل





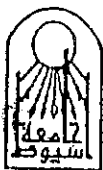

STUDY OF PATTERNS OF BLADDER CANCER IN UPPER EGYPT

11-18/2899/2

THESIS

**SUBMITTED IN PARTIAL FULFILMENT OF
THE MASTER DEGREE IN UROLOGY**

PRESENTED BY

AHMAD SHEHATA ELAZAB ALY
M.B.B.Ch. (Assiut)

SUPERVISED BY

Prof. Dr. MAGDY ABBAS ELAKKAD
Professor & Chairman of Urology Department
Faculty of Medicine
Assiut University

Prof. Dr. ABDEL-FATTAH I. AHMED **Dr. ABDEL-MONEM M. ABOZEID**
Professor of Urology Assistant Professor of Urology
Faculty of Medicine Faculty of Medicine, Sohag
Assiut University South Valley University

**FACULTY OF MEDICINE
ASSIUT UNIVERSITY**

1997



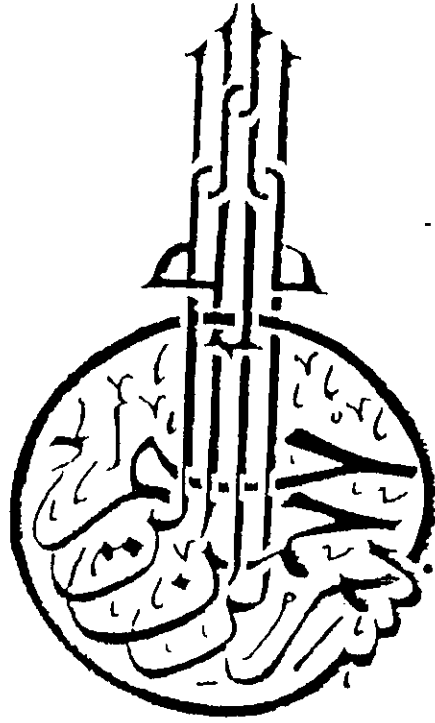

.. نَرْفَعُ دَرَجَاتٍ مِّنْ نَّشَأِهِ
وَفَوْقَ كُلِّ ذِي عِلْمٍ

عَلِيمٌ
صَدَقَ اللَّهُ الْعَظِيمُ

الآية ٢٦ من
سورة يوسف

To The Memory Of My Father,

Prof. Dr. Shehata El-Azab

El-Kassas , Who Did Everything

For Me; I'll Never Forget Him.



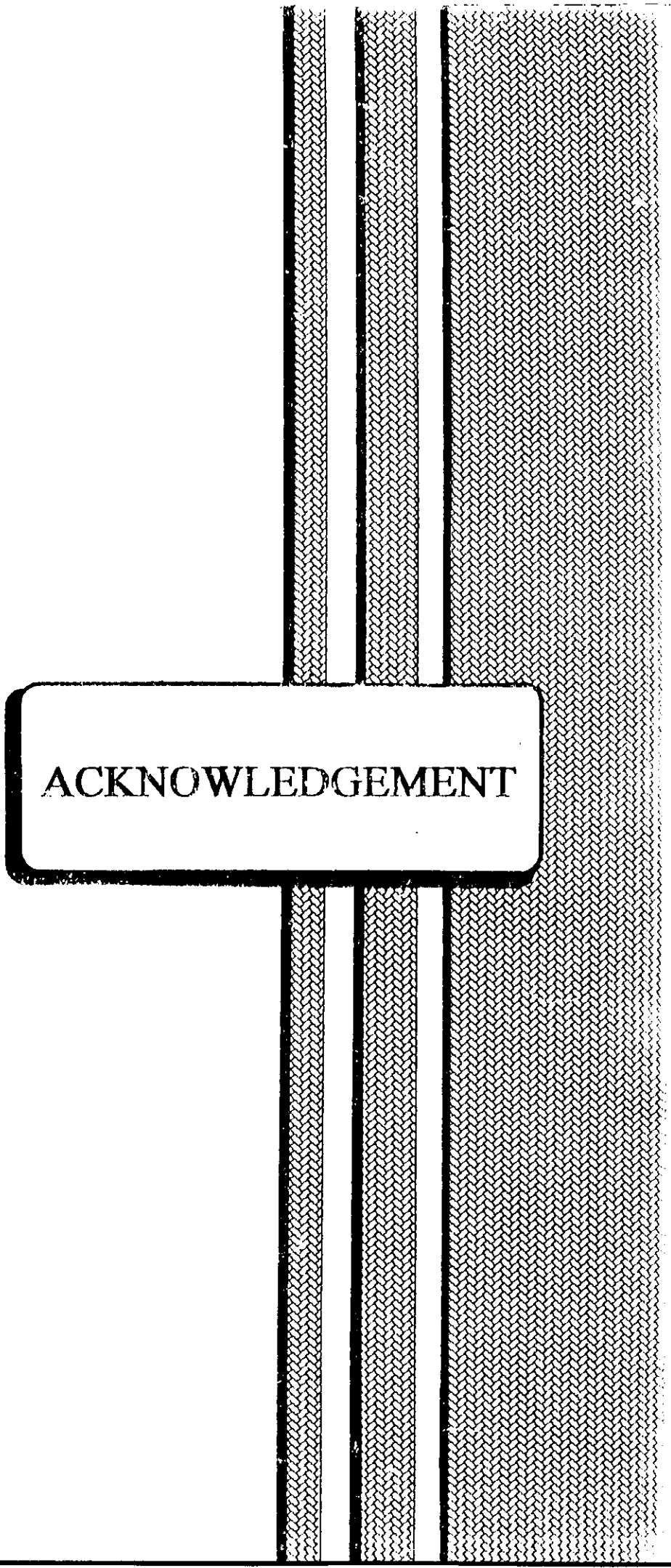

ACKNOWLEDGEMENT

ACKNOWLEDGMENT

I would like to express my sincere thanks to **Dr. Magdy Abbas El-Akkad**, Professor and Chairman of Urology Department, Faculty of Medicine, Assiut University for supervising, providing technical advice and preparation of this manuscript.

I am greatly indebted to **Dr. Abdel-Fattah Ibrahim**, Professor of Urology, Faculty of Medicine, Assiut University for his sincere help and valuable guidance during carrying out this work.

My great thanks to **Dr. Abdel-Monem M. Abouzeid**, Assistant Professor of Urology, Faculty of Medicine, Sohag, South Valley University, for his valuable advice.

Deep thanks to all staff members of Urology Department, Assiut University for their generous help and advice throughout the whole course of the study.

I wishes to express my deep gratitude to my colleagues of

for their co-operation.



ACKNOWLEDGMENT

I would like to express my sincere thanks to **Dr. Magdy Abbas El-Akkad**, Professor and Chairman of Urology Department, Faculty of Medicine, Assiut University for supervising, providing technical advice and preparation of this manuscript.

I am greatly indebted to **Dr. Abdel-Fattah Ibrahim**, Professor of Urology, Faculty of Medicine, Assiut University for his sincere help and valuable guidance during carrying out this work.

My great thanks to **Dr. Abdel-Monem M. Abouzeid**, Assistant Professor of Urology, Faculty of Medicine, Sohag, South Valley University, for his valuable advice.

Deep thanks to all staff members of Urology Department, Assiut University for their generous help and advice throughout the whole course of the study.

I wishes to express my deep gratitude to my colleagues of Urology Department, Assiut University for their co-operation.



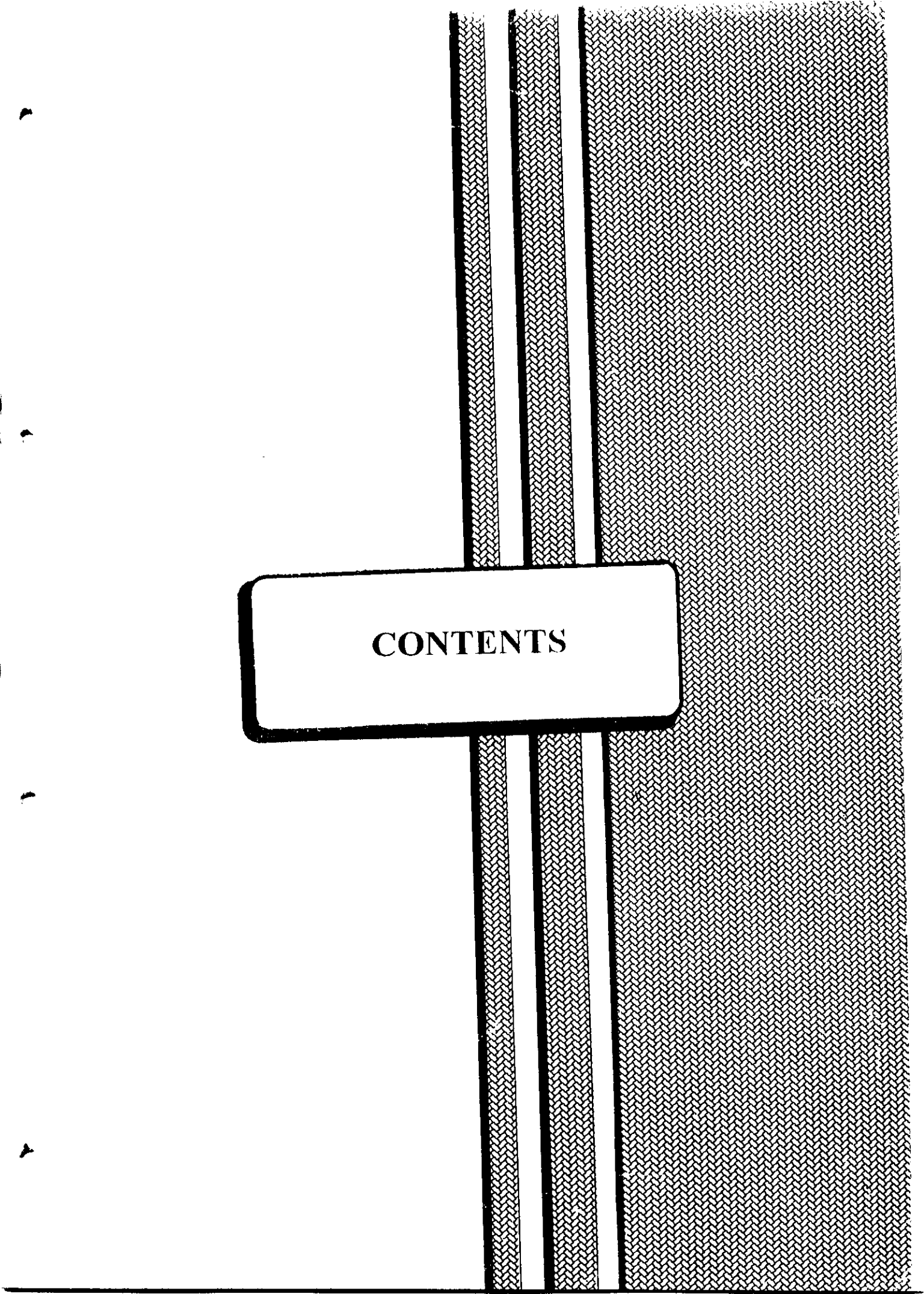

CONTENTS

CONTENTS

	Page
* Introduction and Aim of the Work -----	1
* Review of Literature -----	4
- Historical Background -----	4
- Epidemiology -----	7
- Pathology -----	14
- Methods of Diagnosis -----	54
* Materials and Methods -----	79
* Results -----	82
* Discussion -----	112
* Summary and Conclusion -----	128
* References -----	133
* Arabic Summary -----	-

The background of the page features a large, faint crosshair centered on the page. The vertical and horizontal bars of the crosshair are composed of three parallel lines. The outermost lines are filled with a dense, repeating hatched pattern, while the central line is a solid white stripe.

*INTRODUCTION
&
AIM OF THE WORK*