

بسم الله الرحمن الرحيم





شبكة المعلومات الجامعية التوثيق الالكتروني والميكروفيلم



جامعة عين شمس

التوثيق الإلكتروني والميكروفيلم

قسم

نقسم بالله العظيم أن المادة التي تم توثيقها وتسجيلها
علي هذه الأقراص المدمجة قد أعدت دون أية تغيرات



يجب أن

تحفظ هذه الأقراص المدمجة بعيدا عن الغبار





بعض الوثائق الأصلية تالفة





بالرسالة صفحات
لم ترد بالأصل





B N 7 2 2

Posterior Segment Complications after Cataract Extraction

Thesis

Submitted for partial fulfillment of
Master Degree in Ophthalmology

By

Usama Abd El-Moneim Elsoghair
M.B.B.Ch. (Assiut University)

Supervised by

Prof. Dr. Omar Mohammed Ali
*Professor of Ophthalmology,
Faculty of Medicine, Assiut University*

Prof. Dr. Mohammed Tarek Abd El-Moneim
*Professor of Ophthalmology,
Faculty of Medicine, Assiut University*

Dr. Hassan Lotfy Fahmy
*Assistant Professor of Ophthalmology,
Faculty of Medicine, Assiut University*

**Faculty of Medicine
Assiut University**

1999

بِسْمِ اللَّهِ الرَّحْمَنِ الرَّحِيمِ

﴿وَاللَّهُ أَخْرَجَكُمْ مِنْ بَطُونَ
أَمْهَاتِكُمْ لَا تَعْلَمُونَ شَيْئًا وَجَعَلَ
لَكُمْ السَّمْعَ وَالْأَبْصَارَ وَالْأَفْئِدَةَ
لَعَلَّكُمْ تَشْكُرُونَ﴾

((سورة النحل .. آية ٧٨))

To .. My Mother

To .. My Father

To .. My Fiancee (Azza)

Usama Elsoghair 

A decorative graphic consisting of a dark, textured ribbon that forms a horizontal frame. The ribbon has a wavy, undulating top edge and a straight bottom edge. At each end, the ribbon folds back on itself, creating a loop-like effect.

ACKNOWLEDGEMENT

ACKNOWLEDGMENT

Thanks to ALLAH, Almighty

Praise be to **ALLAH**, The Merciful, The Compassionate for all the countless gifts and support I have blessed with. Of these gifts, those persons who were assigned to supervise my work and guide me to bring successfully this thesis.

I would like to express my deepest gratitude and sincere indebtedness to **Professor Dr. Omar Mohammed Ali**, Professor of Ophthalmology, Faculty of Medicine, Assiut University, for choicing the research topic, his great encouragement, continuous help and giving me unlimited time and effort for very close supervision throughout this work. It is a great honour to work under his supervision.

I would like to express my deepest appreciation and sincerity to **Professor Dr. Mohammed Tarek Abd El-Moneim**, Professor of Ophthalmology, Faculty of Medicine, Assiut University, for his Whole hearted support, continuous help and concern in supervising every part of this work.

I would like to express my immense gratitude to **Dr. Hassan Lotfy Fahmy**, Assistant Professor of Ophthalmology, Faculty of Medicine, Assiut University, for his guidance, keen supervision and fruitful discussion.

Lastly, all my gratitude and thanks to my colleagues, and every kind hand that helped me in this work.

Usama Elsoghair 



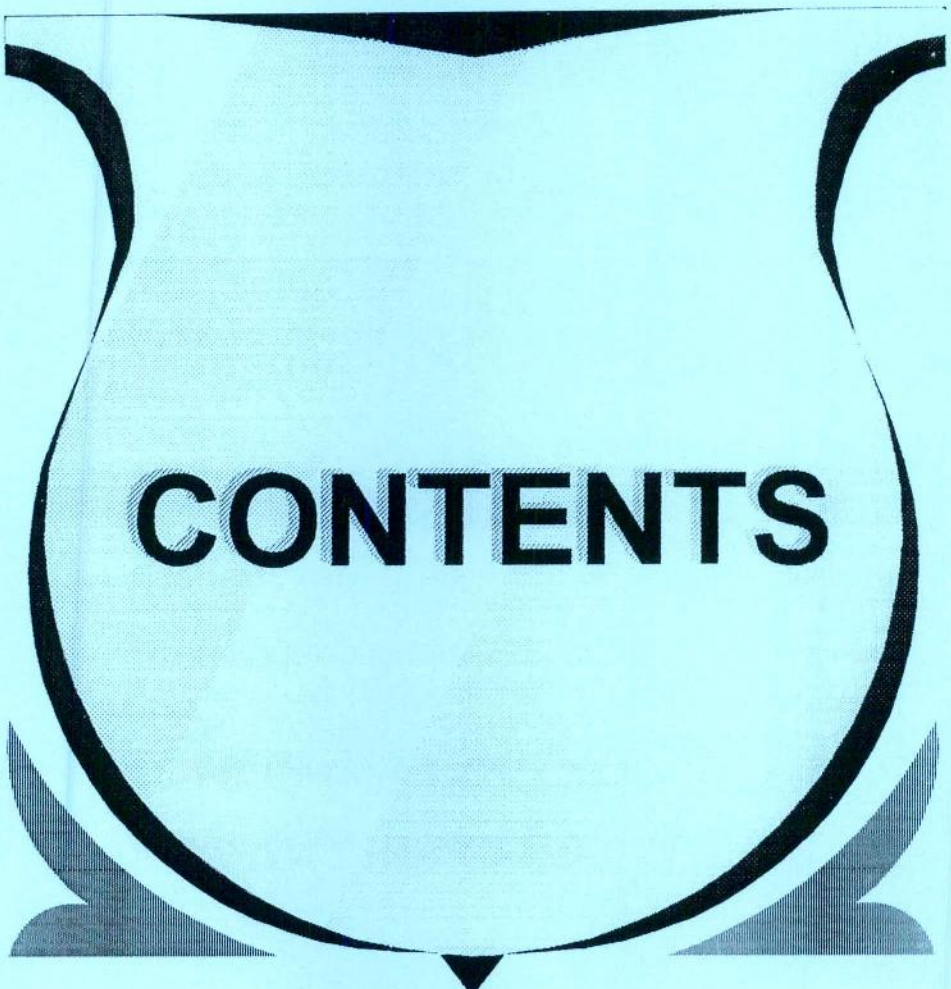

CONTENTS

CONTENTS

	Page
ABBREVIATIONS	
INTRODUCTION AND AIM OF THE WORK	1
REVIEW OF LITERATURE.	3
♦ Operative loss of vitreous and its sequelae	3
♦ Choroidal haemorrhage	6
♦ Vitreous haemorrhage	7
♦ Retinal haemorrhage	9
♦ Retinal detachment	9
♦ Endophthalmitis	25
♦ Cystoid macular oedema	38
♦ Choroidal detachment	45
♦ Dropped nucleus and retained lens fragments	48
♦ Posterior segment complications of IOL implantation	50
♦ Retinal phototoxicity from the operating microscope during cataract extraction and IOL implantations	51
♦ Intravitreal phaco-chopper fragment	54
♦ Posterior segment complications of Nd:YAG laser posterior capsulotomy	54
♦ Course of diabetic retinopathy following cataract surgery	57
♦ Age-related maculopathy and cataract surgery	58
♦ Postoperative alteration at the posterior pole of the fundus	59
MATERIAL AND METHODS	63
RESULTS	66
DISCUSSION	91
SUMMARY AND CONCLUSION	102
REFERENCES	104
ARABIC SUMMARY	



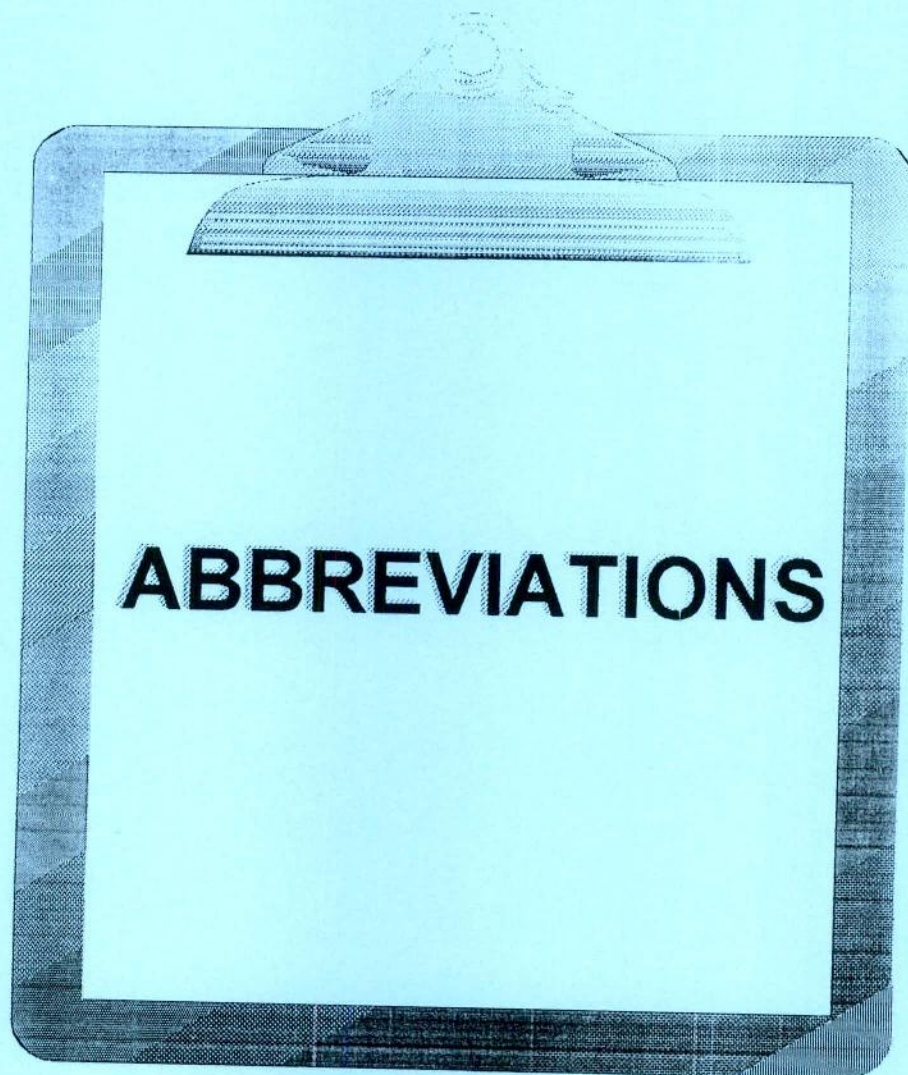

List of Abbreviations

AC	: Anterior chamber
ACIOL	: Anterior chamber intraocular lens
AION	: Anterior ischaemic optic neuropathy
ARD	: Aphakic retinal detachment
ARMD	: Age-related macular degeneration
CME	: Cystoid macular oedema
CRAO	: Central retinal artery occlusion
CRVO	: Central retinal vein occlusion
DM	: Diabetes mellitus
ECCE	: Extracapsular cataract extraction
ECH	: Expulsive choroidal haemorrhage
FERG	: Focal electroretinogram
I/A	: Irrigation aspiration
ICCE	: Intracapsular cataract extraction
IOL	: Intraocular lens.
IOP	: Intraocular pressure
JARD	: Juvenile aphakic retinal detachment
JPRD	: Juvenile phakic retinal detachment
LCH	: Limited choroidal haemorrhage
Nd: YAG	: Neodymium-Yttrium Aluminium Garnett
PCIOL	: Posterior chamber intraocular lens
PERG	: Pattern electroretinogram
PKE	: Phacoemulsification
PKRP	: Phocoemulsification retinal detachment
PMMA	: Polymethyl metacrylate
PPCME	: Pseudophakic cystoid macular oedema
PPRD	: Pseudophakic retinal detachment
PRD	: Phakic retinal detachment
PSC	: Posterior segment complications
PVD	: Posterior vitreous detachment
PVR	: Proliferative vitreoretinopathy
RD	: Retinal detachment
RPE	: Retinal pigment epithelium
UV	: Ultraviolet
VA	: Visual acuity

INTRODUCTION AND AIM OF THE WORK

